

00000472.074904

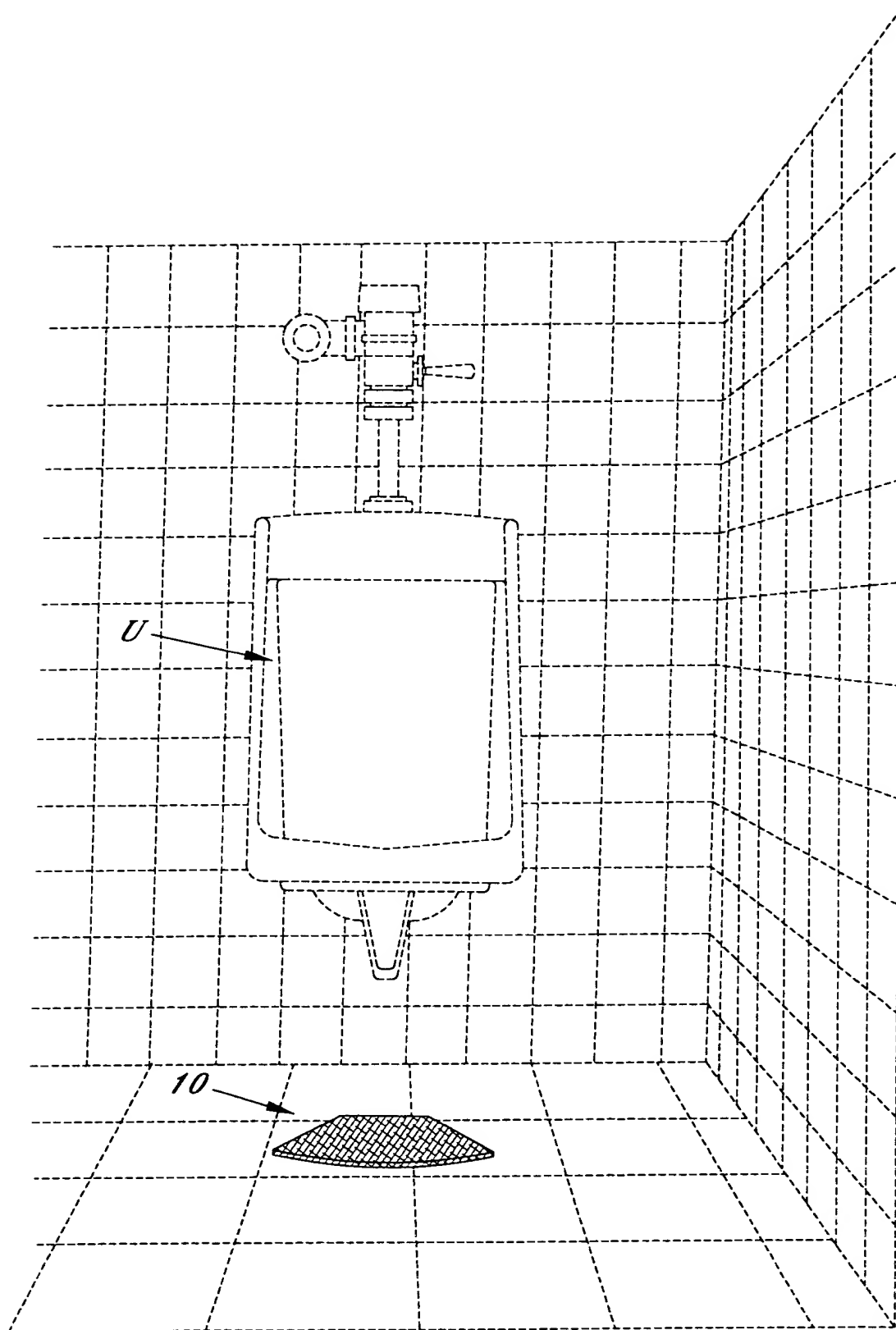

Fig. 4

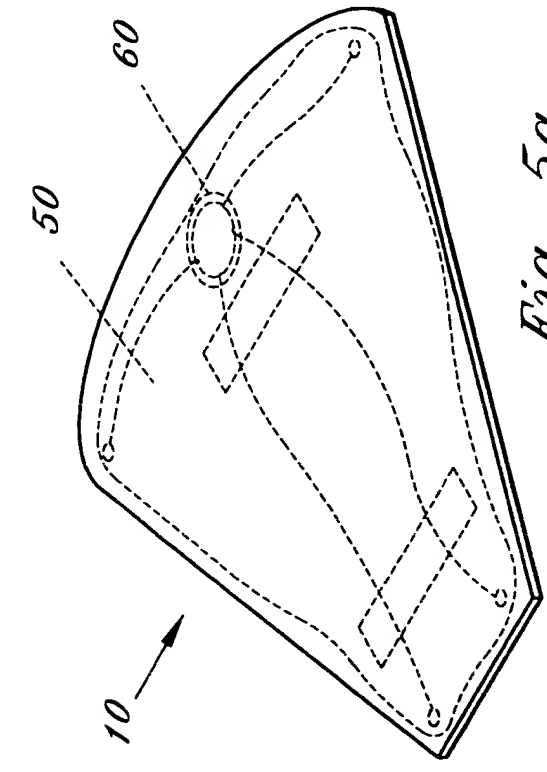

Fig. 5a

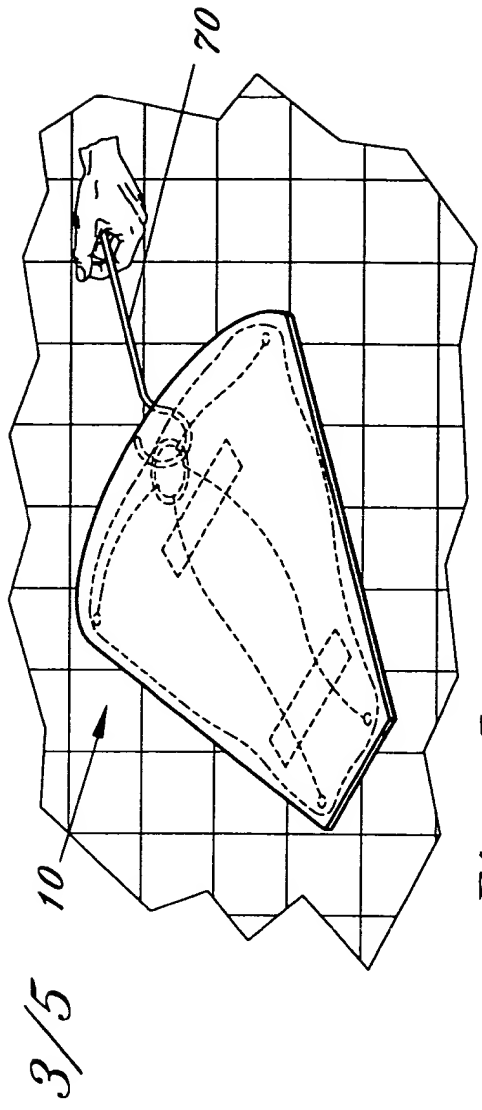

Fig. 5c

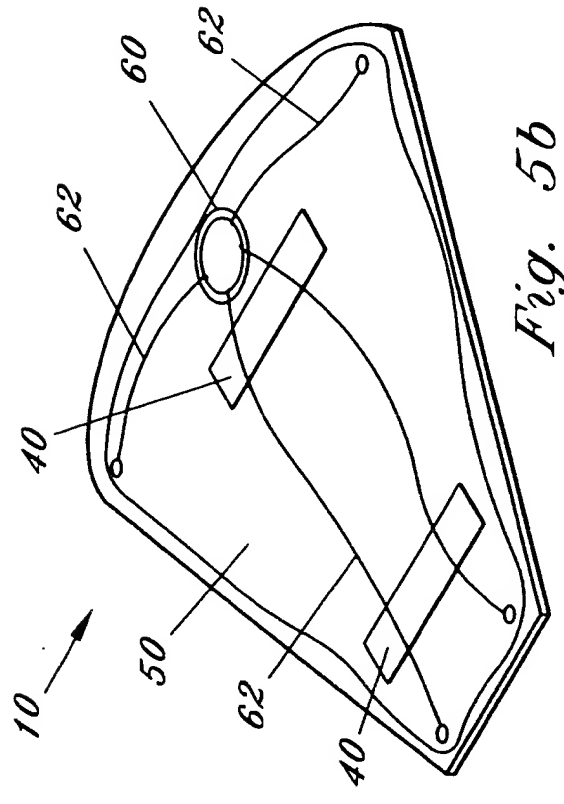

Fig. 5b

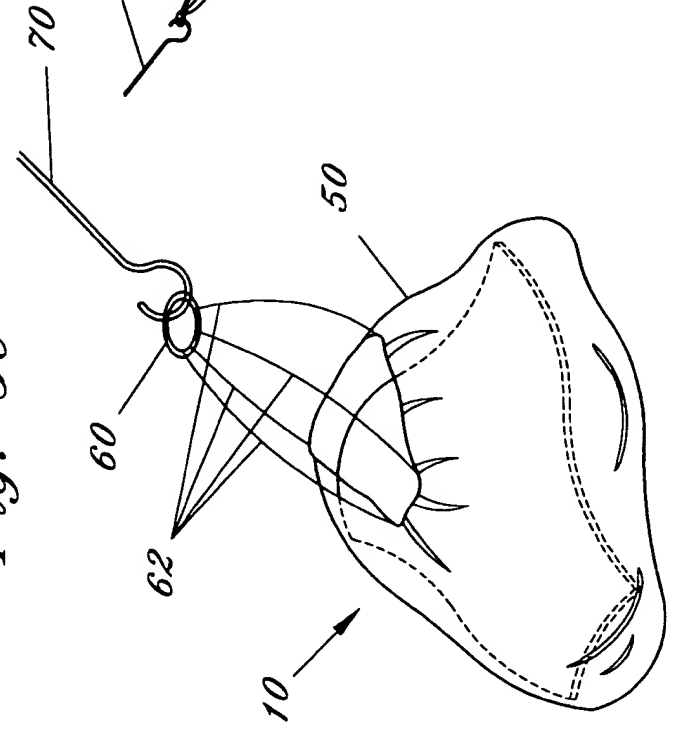

Fig. 5d

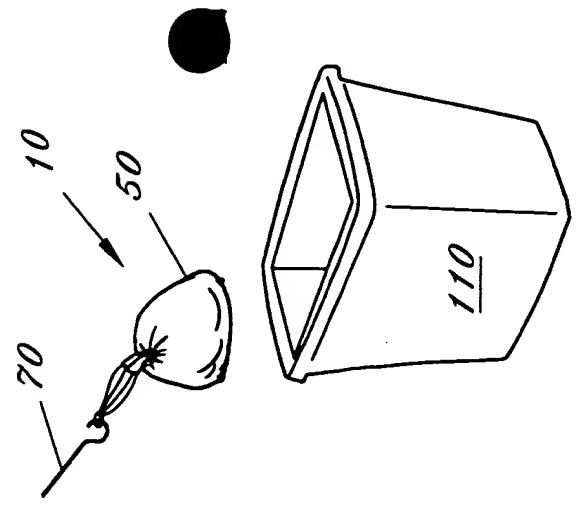

Fig. 5e

09909472.074904



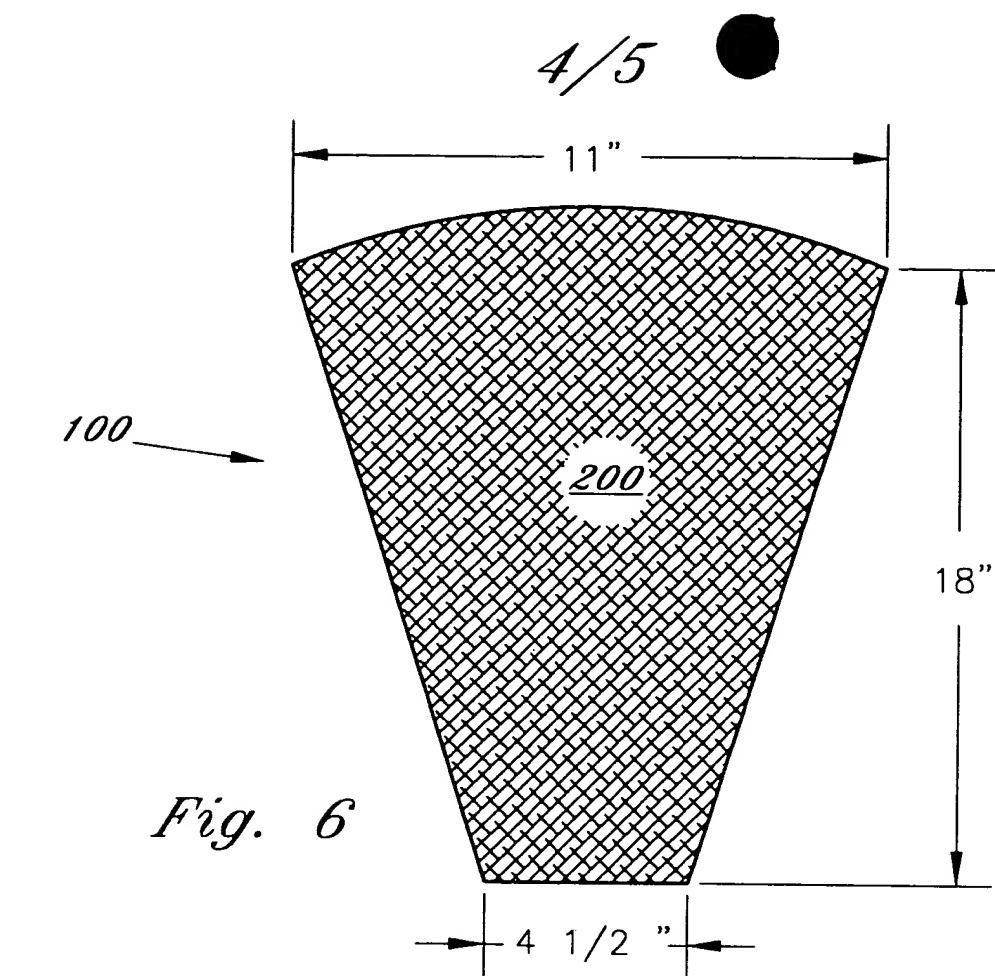

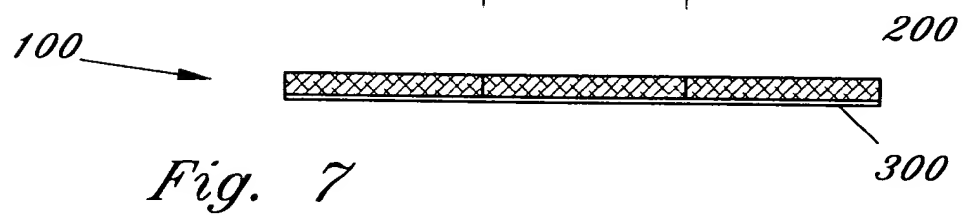

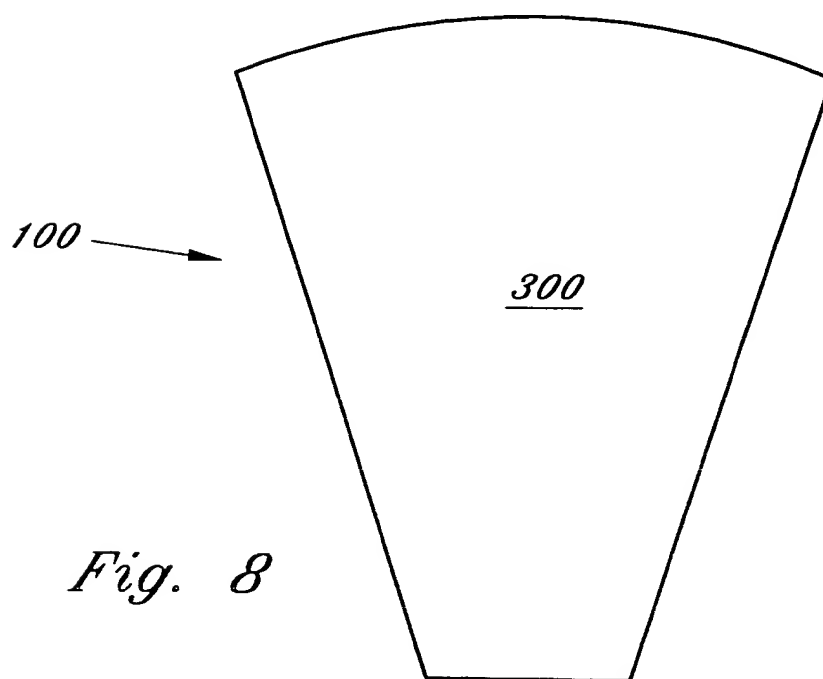

05509472.074904

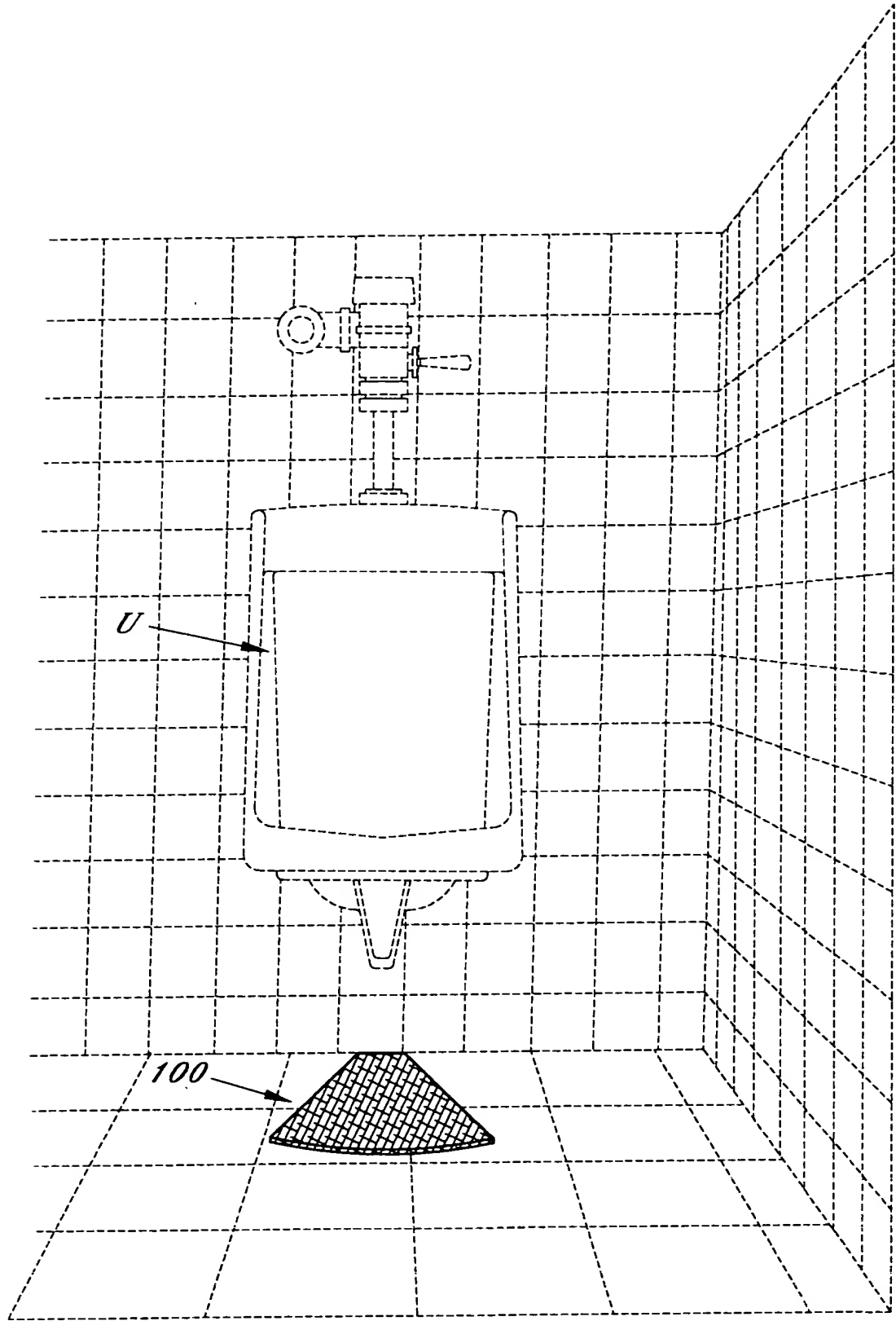

Fig. 9